# **Cases Journal**



# Case Report

**Open Access** 

# Primary pancreatic leiomyosarcoma: a case report

Shams Ul Islam Muhammad\*1,3, Faisal Azam¹ and Stokes Zuzana²

Address: <sup>1</sup>Department of Medical oncology, Churchill Hospital, Oxford, OX3 7LJ, UK, <sup>2</sup>Department of Clinical Oncology, United Lincolnshire Hospitals NHS Trust, Lincoln, LN2 5QY, UK and <sup>3</sup>Department of Medical oncology, Churchill Hospital, Oxford, OX3 7LJ, UK

Email: Shams Ul Islam Muhammad\* - drmshams@hotmail.com; Faisal Azam - drfaisalazam@hotmail.co.uk; Stokes Zuzana - zuzana.stokes@ulh.nhs.uk

\* Corresponding author

Published: 28 October 2008

Cases Journal 2008, 1:280 doi:10.1186/1757-1626-1-280

This article is available from: http://www.casesjournal.com/content/1/1/280

© 2008 Muhammad et al; licensee BioMed Central Ltd.

This is an Open Access article distributed under the terms of the Creative Commons Attribution License (<a href="http://creativecommons.org/licenses/by/2.0">http://creativecommons.org/licenses/by/2.0</a>), which permits unrestricted use, distribution, and reproduction in any medium, provided the original work is properly cited.

Received: 15 June 2008 Accepted: 28 October 2008

# **Abstract**

**Background:** Leiomyosarcoma are malignant tumours of the soft tissues. It is most commonly found in the stomach, small intestine and retroperitoneum. Primary pancreatic leiomyosarcoma is extremely rare and only 22 cases have been reported in the literature since 1951. Its prognosis is poor and the palliative treatment is only aimed at symptomatic improvement.

Case presentation: We report case of primary pancreatic leiomyosarcoma with liver metastases in a 73 year old man who presented with weight loss, epigastric pain, anorexia, abdominal fullness and obstructive jaundice. Histological examination and Immunohistochemical analysis of liver biopsy specimen confirmed the diagnosis of metastatic leiomyosarcoma. The patient died of disease 3 months after the initial diagnosis.

**Conclusion:** Leiomyosarcoma of the pancreas is an extremely rare malignancy with a poor prognosis. Treatment is aimed at symptomatic improvement and pain management.

# **Background**

The incidence rate for pancreatic cancer is approximately nine new cases per 100,000 people, with the peak incidence in the seventh and eighth decades of life and an average age of 60 to 65 years at diagnosis [1]. The commonest type is an adenocarcinoma.

Primary pancreatic leiomyosarcoma is a rare malignant neoplasm. It accounts for 0.1% of malignant pancreatic cancers [1]. A review of the literature reveals 22 such cases published so far [2]. The majority of the reported cases were diagnosed on autopsy.

Survival in patients with untreated PC is poor. For all stages combined, the 1-year survival rate is 19% and the 5-year survival rate is 4% [1]. The majority (80%) of PCs are

metastatic at the time of diagnosis. Surgical resection (when margin negative, node negative) offers the best possibility for cure, with 5-year survival approaching 40% when performed at specialized major medical institutions [3].

We report a case of Primary leiomyosarcoma of Pancreas occurring in a 73 years old male.

## Case presentation

A 73 years old male presented with 1 month history of weight loss of 16 kilograms, epigastric pain, anorexia, abdominal fullness and jaundice. He was recently diagnosed with diabetes mellitus. Liver was palpable on examination of his abdomen. He had a raised bilirubin and liver enzymes. Abdominal ultrasound & CT scan demon-

strated an enlarged liver containing multiple irregular ill defined lesions including the caudate lobe suggestive of metastases. There was a large enhancing soft tissue mass with a central necrotic area approximately measuring 9.4 × 10 cms in the region of the body of pancreas. This mass was compressing splenic artery and vein. The patient underwent Ultrasound guided liver biopsy. Histological & Immunohistochemical analysis confirmed leiomyosarcoma of the pancreatic origin. This case was discussed in relevant multidisciplinary team meeting. As his disease was already in advanced metastatic phase so he was offered palliative chemotherapy. His condition deteriorated before the chemotherapy & he died after 3 months of the initial diagnosis. No autopsy was conducted.

Histological examination was suggestive of Spindle cell neoplasm (Figures 1 &2). The spindle cells showed mild to moderate nuclear pleomorphism & anisocytosis. There was generally less than 1 mitotic figure per high power field & no abnormal mitotic figures were seen. The spindle cells were positive for desmin & smooth muscle actin. These were negative for cytokeratin (AE1/AE3), HMB45, S100 protein, melanin A, NSE (neuron specific enolase), CD34 and CD 117. The immune profile was suggestive of leiomyosarcoma.

In conclusion, the histological & Immunohistochemical features of the tumour were consistent with low to intermediate grade leiomyosarcoma.

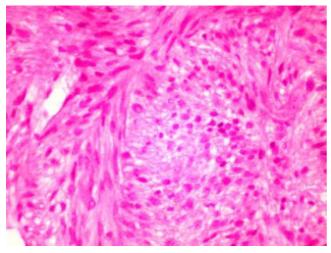

Figure I Photomicrograph of the liver biopsy stained with Haematoxylin and Eosin (H&E) Original magnification × 200.

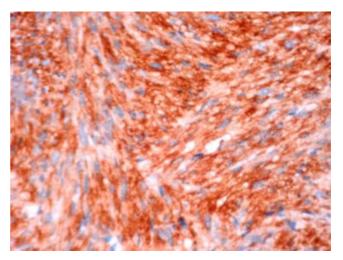

Figure 2
Photomicrograph of the liver biopsy stained with smooth muscle actin (SMA) Original magnification × 200.

#### **Discussion**

Primary pancreatic leiomyosarcoma is a rare malignant neoplasm reported in world literature by only 22 cases up to this time.

We report a case of primary pancreatic leiomyosarcoma. This tumour was involving the body of the pancreas with direct invasion of the splenic vessels along with multiple hepatic secondaries. Complete clinical and radiological evaluation excluded secondary pancreatic involvement by a sarcoma of the retroperitoneal and gastrointestinal origin. Immunohistochemical analysis of the samples confirmed this tumour as a smooth muscle sarcoma.

Leiomyosarcomas involving pancreas consist of primary pancreatic leiomyosarcoma or pancreatic extensions of retroperitoneal and gastro-duodenal sarcomas [2]. Pancreatic mesenchymal tumours consist of malignant peripheral nerve sheath tumours, malignant fibrous histiocytomas, liposarcomas, rhabdomyosarcomas, hemipericytomas & leiomyosarcomas [3]. A detailed clinical evaluation is essential to rule out a primary extra pancreatic leiomyosarcomas. Female genital tract, gastrointestinal tract, soft tissues of the extremities and retroperitoneum are the most commonly affected areas [2].

Table 1 summarizes the clinicopathological data of the 22 reported cases of pancreatic leiomyosarcoma. Abdominal pain, weight loss, epigastric tenderness & abdominal mass are the most commonly presenting symptoms [4]. Pancreatic leiomyosarcoma is more common in fifth decade of life or older (mean age 44.7 years; range 14 to 80 years).

Table 1: Clinicopathological data of reported cases.

Case Number	Year	Author	Age/Sex	Clinical features	Morphological Findings	Clinical management & outcome
I	1951	Ross	80/M	Weight loss, mass, LUQ	Whole pancreas; wide spread metastases without lymph node involvement	Autopsy case
2	1956	Berman & Levene	47/M	Jaundice	Head of pancreas;5.5 cm; no metastases	Pancreatodudenectom y; well I year later
3	1957	Feinberg et al	14/M	Epigastric pain; nausea	Head; II cm; no metastases	Pancreatodudenectom y
4 5	1965 1970	Becker et al Oyamada et al	No data available 47/M	No data available General fatigue, mass, LUQ	Cystic change 15 cm	No data available Nonresectable
6–10	1973	Baylor & Berg (5 cases)	51 (Median), M:3, F:2	No data available	Localized: I; Locally advanced: I; Disseminat ed: 3	No data available
11	1976	Carda et al	56/F	Nausea & vomiting	Whole pancreas	Gastrostomy; died in 9 months
12	1981	lshikawa et al	44/M	Epigastric pain, mass	Head;8 cm,; localized at operation	Pancreatodudenectom y; liver metastases 4 years later
13	1982	Tulha et al	28/F	Weight loss, mass	Head;20 cm	Pancreatodudenectom y; Lung & liver metastases 15 months later
14	1990	Murata et al	55/F	No data available	Head & tail; no metastases	Caudal pancreatectomy
15	1991	Lakhoo & Mannell	68/M	Abdominal pain, weight loss, mass	Body;17 cm; no metastases	Distal pancreatectomy, gastric resection & transverse colectomy; well 2 years later
16	1993	De Alava et al	71/M	Abdominal pain, weight loss	Body;3.6 cm; no metastases	Pancreatectomy
17	1994	Peskova & Fried	68/F	Malena	Head;15 cm; localized	Pancreatodudenectom y;well 3 years later
18	1994	Sato et al	53/F	Abdominal pain, mass	Body;25 cm; no metastases	Distal pancreatectomy
19	1994	Ishii et al	66/M	Incidental finding	Tail;14 cm; wide spread metastases without lymph node involvement	Nonresectable
20	1995	Aranha et al	46/F	Epigastric pain, nausea, vomiting	Body;3 cm; localized	Distal pancreatectomy; dead in 9 months
21	1997	Owen et al	40/M	Abdominal pain	Head;6 cm; no metastases	Pancreatodudenectom y; well 10 year later
22	2000	Nesi et al	76/M	Fever	Tail;8 cm; localized	Distal pancreatectomy; dead in 12 months
23	2007	Present case	73/M	Weight loss, Epigastric pain, abdominal mass	Body;10 cm, hepatic metastases	Nonresectable; dead in 3 months

Males are affected almost twice as compared to females (7:4). The size of the tumours is quite variable ranging from 3 cm to 25 cm (Median, 10.5 cm). It is observed that larger tumour can develop cystic degeneration & can be misdiagnosed as pseudocysts of pancreas [4].

In the documented literature, about 43.5% (10 patients) presented with locally advanced or metastatic disease.

First ever case of pancreatic leiomyosarcoma was diagnosed on autopsy [5]. Three patients died at 3,9 and 33 months respectively after the diagnosis [6,7]. We do not know precisely about the survival outcome of remaining 6 patients.

At the time of diagnosis of leiomyosarcoma, only 13 cases seem to be localised to pancreas & underwent surgical

resection. Followup details are available for only 8 patients. Four patients died of their tumours with in four years time after the initial diagnosis [6,8,9]. Remaining 4 patients were alive & free of symptoms at 1,3,4,6 years after the initial surgical management [10-12].

Large tumour size is not a precise predictor of adverse outcome. In leiomyomatous tumours mitotic figures are proposed to present the important predicting parameter [13]. Mitotic counts of more than 10 mitoses/10 HPFs is associated with a worse outcome [2].

#### **Conclusion**

The number of cases of pancreatic leiomyosarcoma reported in world literature is limited but what we have learnt that it is a highly malignant tumour which can be metastatic even on first presentation. Extensive surgical resection of tumour is still the best treatment option for localised disease. Metastatic pancreatic leiomyosarcomas have shown only a partial response to chemotherapy.

Treatment is aimed at symptomatic improvement and pain management.

#### Consent

Written informed consent could not be obtained since the patient is deceased and the next of kin were untraceable. We believe this case report contains a worthwhile clinical lesson which could not be as effectively made in any other way. We expect that the next of kin would not object to the publication since the patient remains anonymous.

## **Competing interests**

The authors declare that they have no competing interests.

#### **Authors' contributions**

SIM & FA carried out the literature search and drafted the manuscript. SZ approved the version to be published. All authors read and approved the final manuscript

## **Acknowledgements**

Histological examination of the Liver biopsy was performed by Dr. W. M. Peters, Consultant Pathologist, United Lincolnshire Hospitals NHS Trust, Lincoln UK. Histological images were also provided by him.

Radiological examination of CT scan of abdomen was performed by Dr. M. Aslam, Consultant Radiologist, United Lincolnshire Hospitals NHS Trust, Lincoln UK.

#### References

- 1. American Cancer Society: Facts and figures Atlanta, GA; 2002.
- Baylor SM, Berg JW: Cross-classification and survival characteristics of 5000 cases of cancer of the pancreas. J Surg Oncol 1973, 5:335-358.
- Sohn TA, Yeo CJ, Cameron JL, Koniaris L, Kaushal S, Abrams RA, Sauter PK, Coleman J, Hruban RH, Lillemoe KD: Resected adenocarcinoma of the pancreas—616 patients: results, outcomes, and prognostic indicators. J Gastrointest Surg 2000, 4:567.

- Sato T, Asanuma Y, Nanjo H, Arakawa A, Kusano T, Koyama K, Shindo M: A resected case of giant leiomyosarcoma of the pancreas. J Gastroenterol 1994, 29:223-227.
- Nesi G, Pantalone D, Ragionieri I, Amorosi A: Primary Leiomyosarcoma of the Pancreas. A Case Report and Review of the Literature. Arch Pathol Lab Med 2001, 125(1):152-5.
- Becker WF, Welsh RA, Pratt HS: Cystadenoma and cystadenocarcinoma of the pancreas. Ann Surg 1965, 161:845-860.
- Peskova M, Fried M: Pancreatic tumor of mesenchymal origin—an unusual surgical finding. Hepatogastroenterology 1994, 41:201-203.
- Berman JK, Levene N: Sarcoma of the pancreas. Arch Surg 1956, 73:894-896.
- Feinberg SB, Margulis AR, Lober P: Roentgen findings in leiomyosarcoma of the pancreas. Minn Med 1957, 40(7):505-506.
- Tulha AN, Concone H, Camargo VI, Pessoa A: Pancreatic leiomyosarcoma. Report of a surgically treated case. AMB Rev Assoc Med Bras 1982, 28(7-8):188-189.
- 11. Lakhoo K, Mannell A: Pancreatic leiomyosarcoma. A case report. S Afr J Surg 1991, 29:59-60.
- Ishii H, Okada S, Okazaki N, Nose H, Yoshimori M, Aoki K, Tsuda H, Hirohashi S: Leiomyosarcoma of the pancreas: report of a case diagnosed by fine needle aspiration biopsy. Jpn J Clin Oncol 1994, 24:42-45.
- Aranha GV, Simples PE, Veselik K: Leiomyosarcoma of the pancreas. Int J Pancreatol 1995, 17:95-97.

Publish with **Bio Med Central** and every scientist can read your work free of charge

"BioMed Central will be the most significant development for disseminating the results of biomedical research in our lifetime."

Sir Paul Nurse, Cancer Research UK

Your research papers will be:

- available free of charge to the entire biomedical community
- peer reviewed and published immediately upon acceptance
- cited in PubMed and archived on PubMed Central
- ullet yours you keep the copyright

Submit your manuscript here: http://www.biomedcentral.com/info/publishing\_adv.asp

