

Combined anomalous origin of a left inferior thyroid artery and a left vertebral artery: a case report

Konstantinos Natsis*, Matthaios Didagelos, Georgios Noussios, Aspasia Adamopoulou, Elisavet Nikolaidou and Georgios Paraskevas

Address: Department of Anatomy, Medical School of Aristotle University of Thessaloniki, P.O. Box: 300, P. Code: 54124, Thessaloniki, Greece

 $\label{eq:comparison} Email: KN^* - natsis@med.auth.gr; MD - manthosdid@yahoo.gr; GN - geornous@hotmail.com; AA - billisdid@yahoo.gr; EN - elsaki_nik@yahoo.gr; GP - g_paraskevas@yahoo.gr = for the state of the s$

* Corresponding author

Published: 26 May 2009

Cases Journal 2009, 2:7400 doi: 10.1186/1757-1626-2-7400

This article is available from: http://casesjournal.com/casesjournal/article/view/7400

© 2009 Natsis et al; licensee Cases Network Ltd.

This is an Open Access article distributed under the terms of the Creative Commons Attribution License (<u>http://creativecommons.org/licenses/by/3.0</u>), which permits unrestricted use, distribution, and reproduction in any medium, provided the original work is properly cited.

Abstract

An abnormal origin of a left inferior thyroid artery from the left vertebral artery that in turn originated from the aortic arch was observed on a 72-year-old Caucasian male cadaver during a dissection anatomy practice. We describe in detail the morphology of this extremely rare anatomical variation and refer to its clinical importance.

Introduction

Variations have been described for almost every artery of the human body each one having more or less clinical significance, except from the pure anatomical interest [1].

The inferior thyroid artery usually originates from the thyrocervical trunk. However it may also originate from the subclavian artery and rarely from the common carotid artery, aortic arch, brachiocephalic trunk, internal thoracic artery, pericardiophrenic artery, vertebral artery or as a common stem with the contralateral inferior thyroid, dorsal scapular and suprascapular arteries [1].

The left vertebral artery usually originates from the first part of the subclavian artery but it may also arise from the left common carotid artery, from the root of the subclavian, close to the aortic arch, or directly from the aortic arch [1].

Case presentation

During an anatomy practice, at the Department of Anatomy of the Medical School of Aristotle University of Thessaloniki, a 72-year-old, Greek, Caucasian, formaline-embalmed male cadaver was dissected, in accordance with all legal requirements posed by the University's Ethical Committee, and a rare anatomical variation in the vessels of the aortic arch was observed. His height was 1.77 m and his weight 85 kg. There were no pathological conditions concerning the neck and the mediastinum vessels. The cause of death was myocardial infarction. The complete medical history of the cadaver was not available.

After resection of the anterior thoracic wall and anatomical dissection of the ascending aorta and the great vessels arising from it, we observed that the left vertebral artery originated from the root of the left subclavian artery, close to the aortic arch. Following its route upwards to the neck we came across another arterial branch that arose from it

Received: 5 January 2009 Accepted: 16 March 2009

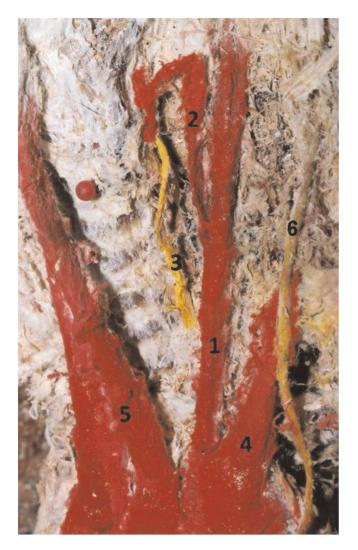

Figure 1. Cadaveric photo after highlighting in colour the anatomical structures of interest. Left vertebral artery (1) arising from the root of the left subclavian artery (4), close to the aortic arch and behind the left common carotid artery (5). The left inferior thyroid artery (2) originates from the left vertebral and supplies the thyroid gland. The recurrent laryngeal nerve (3) originating from the vagus nerve (6) can also be seen emerging behind the inferior thyroid artery.

having an upward and to the midline course. Carefully dissecting this smaller artery from the surrounding connective tissue we reached the thyroid gland, concluding that it was the inferior thyroid artery. The recurrent laryngeal nerve was found deep to it and it was also revealed. The observations were photographed and documented on diagrams (Figures 1 and 2).

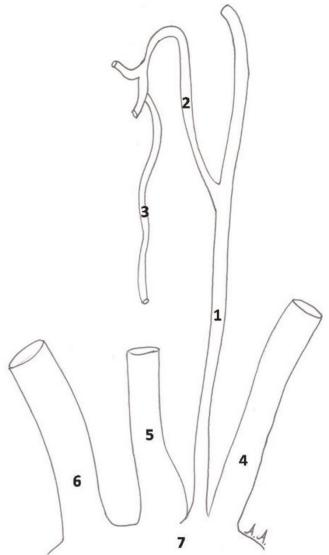

Figure 2. Schematic drawing explaining the anatomical structures described on Figure I. (1) Left vertebral artery, (2) Left inferior thyroid artery, (3) Recurrent laryngeal nerve, (4) Left subclavian artery, (5) Left common carotid artery retracted to the right side, (6) Brachiocephalic trunk, (7) Aortic arch.

In conclusion the morphology of the aortic branches (from right to left) was:

1. Brachiocephalic trunk, with right subclavian and right common carotid artery.

2. Left common carotid artery.

3. Left vertebral artery, in touch with the root of the left subclavian artery and giving rise higher to the left inferior thyroid artery.

4. Left subclavian artery.

The remaining vasculature of the upper thorax and the neck was according to the normal pattern.

Discussion

The variations reported on the aortic arch branching are numerous. There may be from one to six branches. What is commonly described as "normal" aortic arch is that giving rise to three branches: 1. brachiocephalic trunk, which in turn branches to the right subclavian and to the right common carotid artery, 2. left common carotid artery and 3. left subclavian artery [1,2].

The vertebral artery arises from the superoposterior aspect of the first part of the subclavian artery. It passes through the foramina in the transverse processes of all of the cervical vertebrae except from the seventh one, curves medially behind the lateral mass of the atlas and enters the cranium via the foramen magnum. Occasionally it may enter the cervical vertebral column via the fourth, fifth or seventh cervical vertebra [2]. The left vertebral artery arising from the aortic arch is the third most common aortic arch branching pattern with an incidence of 0.79-8% [1,3,4]. This variation plays an important role for vascular surgeons, neurosurgeons and thorax surgeons because vertebral artery injury is a known complication of the extended lateral decompression during anterior cervical spine surgery, which can result in exsanguinations and permanent neurologic deficits [5]. Moreover, the vertebral artery may be wrongly considered to be occluded or diseased, either by eluding catheterization during angiography or by lying outside the region of interest during noninvasive studies such as CT angiography, MR angiography or Doppler sonography [6,7]. There is also a report concluding that left vertebral artery of aortic origin is associated with a predilection for vertebral artery dissection in comparison to vertebral artery of subclavian artery origin [8].

The inferior thyroid artery normally arises from the thyrocervical trunk, a branch of the subclavian artery. It loops upwards anterior to the medial border of the scalenus anterior, turns medially just below the sixth cervical transverse process, then descends on longus colli muscle to the lower border of the thyroid gland. It passes anterior to the vertebral vessels and posterior to the carotid sheath and its contents. On the left side, near its origin, the artery is crossed anteriorly by the thoracic duct as the latter

curves inferolaterally to its termination [2]. The inferior thyroid artery has a variable branching pattern and is closely associated with the recurrent laryngeal nerve. The nerve can be found deep to the inferior thyroid artery, superficially or between branches of the artery [9,10]. Furthermore, at the level of the inferior thyroid artery, branches of the recurrent laryngeal nerve that are extralaryngeal may be present. Preservation of all those branches is important during thyroidectomy [11].

According to the literature the inferior thyroid artery may originate from the vertebral artery in 0.7% [12] of individuals. No certain clinical impact of this variation is described. However it should be known by neck surgeons in order to avoid implications during thyroidectomy, while trying to ligate the regional vessels. Vascular interventionalists and angiographers should also bear in mind this variation during inferior thyroid artery catheterization either diagnostic or therapeutic, in case of an aneurysm or a rupture at the thyroid region [13,14].

Although many variations of the vertebral and the inferior thyroid artery alone have been reported a combined variation of these arteries is extremely rare. The case described here, with the left inferior thyroid artery arising from the left vertebral artery originating in turn from the aortic arch, is mentioned only by Adachi in his classical cadaveric studies and by Sartor in an angiographic case report [12,15].

List of abbreviations

CT, Computer Tomography; MR, Magnetic resonance.

Consent

The cadaver was donated to the Department of Anatomy of the Medical School of Aristotle University of Thessaloniki, Greece with a written consent before his death, that his body would be treated according to all ethical laws only for educational purposes, including any publications that would come up during dissection and would promote the medical science. A copy of the written consent is available for review by the Editor-in-Chief of this journal.

Competing interests

The authors declare that they have no competing interests.

Authors' contributions

KN, MD, GN, AA, EN and GP were involved in the dissection of the cadaver. KN, AA and EN obtained the photos. KN, GN and GP supervised the manuscript writing. MD performed the literature review and wrote the draft of the manuscript. AA drew the schema of Figure 2. All authors read and approved the final manuscript.

References

- Bergman RA, Thompson SA, Afifi AK, Saadeh FA. Compedium of human anatomic variation: Catalog, atlas and world literature. Baltimore and Munich: Urban & Schwarzenberg; 1988:99-103.
- Ellis H, Healy JC, Johnson D, Williams A. The Anatomical Basis of Clinical Practice. Neck. In Gray's Anatomy. 39th Edition. Editor in Chief Standring S. Edinburgh: Elsevier Churchill Livingstone; 2005:549-551.
- 3. Liechty JD, Shields TW, Anson BJ: Variations pertaining to the aortic arches and their branches. *Q Bull Northwest Univ Med Sch* 1957, 31:136-143.
- 4. Natsis KI, Tsitouridis IA, Didagelos MV, Fillipidis AA, Vlasis KG, Tsikaras PD: Anatomical variations in the branches of the human aortic arch in 633 angiographies: clinical significance and literature review. Surg Radiol Anat in press.
- 5. Lu J, Ebraheim NA: The vertebral artery: surgical anatomy. Orthopedics 1999, 22:1081-1085.
- 6. Goray BV, Joshi RA, Garg A, Merchanta S, Yadava B, Maheshwariaet M: Aortic Arch Variation: A Unique Case with Anomalous Origin of Both Vertebral Arteries as Additional Branches of the Aortic Arch Distal to Left Subclavian Artery. Am J Neuroradiol 2005, 26:93-95.
- Eisenberg R, Vines F, Taylor S: Bifid origin of the left vertebral artery. Radiology 1986, 159:429-430.
- Komiyama M, Morikawa T, Nakajima H, Nishikawa M, Yasui T: High incidence of arterial dissection associated with left vertebral artery of aortic origin. Neurol Med Chir (Tokyo) 2001, 41:8-12.
- 9. Reed AF: Relations of inferior laryngeal nerve to inferior thyroid artery. Anat Rec 1943, 85:17.
- 10. Campos BA, Henriques PRF: Relationship between the recurrent laryngeal nerve and the inferior thyroid artery: a study in corpses. Rev Hosp Clin Fac Med S Paulo 2000, 55:195-200.
- Skandalakis JE, Carlson GW, Colborn GL, Mirilas P, Skandalakis LJ, Kingsnorth AN, Skandalakis PN, Weidman TA: Anatomic Complications of Thyroidectomy. In Skandalakis' Surgical Anatomy: The Embryologic Basis of Modern Sugery Volume 1. 1st Edition. Edited by Skandalakis JE. Athens: Paschalidis Medical Publications; 2004:68-73.
- 12. Adachi B: Das arteriensystem der Japaner, Kyoto. Kenkyusha 1928, 1:29-41.
- Marrocco-Trischitta MM, Kahlberg A, Calliari F, Chiesa R: Bilateral aneurysm of the inferior thyroid artery. J Vasc Surg 2007, 45:614.
- Ibis M, Ucar E, Ertugrul I, Boyvat F, Basar O, Ataseven H, Cicek B, Oguz D, Yalinkilic MZ, Akdogan M: Inferior thyroid artery embolization for downhill varices caused by a goiter. Gastrointest Endosc 2007, 65:543-545.
- Sartor K, Freckmann N, Boker DK: Related Anomalies of Origin of Left Vertebral and Left Inferior Thyroid Arteries. Neuroradiology 1980, 19:27-30.

Do you have a case to share?

Submit your case report today

- Rapid peer review
- Fast publication
- PubMed indexing
- Inclusion in Cases Database

Any patient, any case, can teach us something

