



Case report

## Self correction of anterior crossbite: a case report

Chung Wai Mok and Ricky WK Wong\*

Address: Orthodontics, Faculty of Dentistry, The University of Hong Kong, 2/F, 34 Hospital Road, Sai Ying Pun, Hong Kong SAR, PR China

Email: CWM - [hkorthodontics@yahoo.com](mailto:hkorthodontics@yahoo.com); RWKW\* - [fyoung@hkucc.hku.hk](mailto:fyoung@hkucc.hku.hk)

\* Corresponding author

Received: 29 March 2009 Accepted: 24 June 2009 Published: 14 July 2009

Cases Journal 2009, 2:6967 doi: 10.4076/1757-1626-2-6967

This article is available from: <http://casesjournal.com/casesjournal/article/view/6967>

© 2009 Mok and Wong; licensee Cases Network Ltd.

This is an Open Access article distributed under the terms of the Creative Commons Attribution License (<http://creativecommons.org/licenses/by/3.0>), which permits unrestricted use, distribution, and reproduction in any medium, provided the original work is properly cited.

### Abstract

A 9-year-old Chinese boy presented with an anterior crossbite, no treatment was performed at that time because the incisors have open root apices. The crossbite self-corrected after one year. This case demonstrated that an anterior crossbite may self-correct without treatment.

### Introduction

An anterior crossbite is the description of the upper anterior teeth having one or more occlusions at the lingual side of the lower anterior teeth. According to Lin JJ, the prevalence of anterior crossbite was 13.83% in a Taiwanese sample of 7090 elementary and junior high school students. Aged 9 to 15 years old [1]. The presence of anterior crossbites may cause mandibular displacement, if left untreated may lead to restriction of maxillary growth, traumatic occlusion, and may lengthen the treatment time.

### Case presentation

The patient was 9-year-old Chinese boy, was brought to our hospital by his mother to seek treatment for his "wrongly positioned front tooth". His medical and dental histories were non-contributory. On extra-oral examination, his face was symmetrical with a slightly convex lateral profile. Intra-orally the tooth 11 was tipped disto-palatally and was in crossbite with the tooth 42 (Figure 1). Functional mandibular shift was not detected. Radiographic examination showed all permanent teeth developing normally. However teeth 11 and 21 still have wide open root apices (Figure 2). It was reported that orthodontic treatment of a tooth with an open root apex

would produce early closure of the apex, resulting in a short-rooted tooth [2]. Therefore, it was decided to wait until the roots of the upper incisors were more developed before correcting the anterior crossbite. After one year the patient returned for review. The crossbite had improved and teeth 11 and 42 became edge to edge (Figure 3).



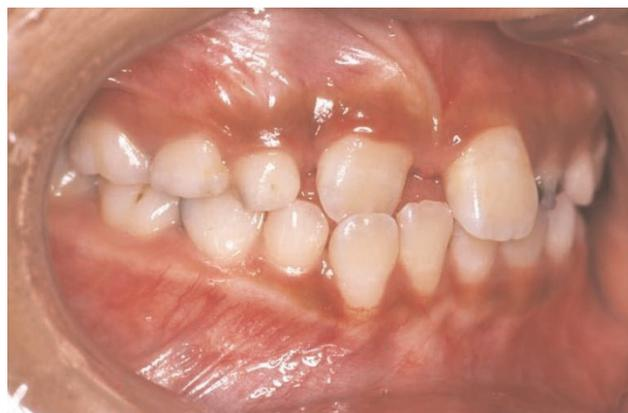

Figure 1. Tooth 11 in crossbite with tooth 42.



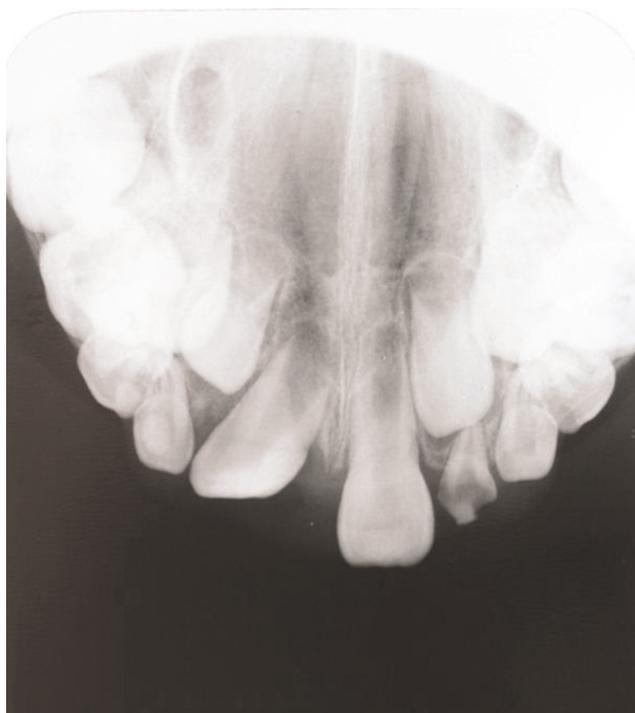

**Figure 2.** Apices of teeth 11 and 21 were still wide open.

However there was slight recession of tooth 42 possibly due to occlusal trauma (Figure 4). Since the crossbite was improving, it was decided to keep the case under observation.

The case was followed up to permanent dentition. A palatal arch type space maintainer was placed to minimise space loss in the upper arch. The crossbite further self-corrected to normal overbite and overjet. The gingival condition of 42 improved (Figure 5). Apices of teeth 11



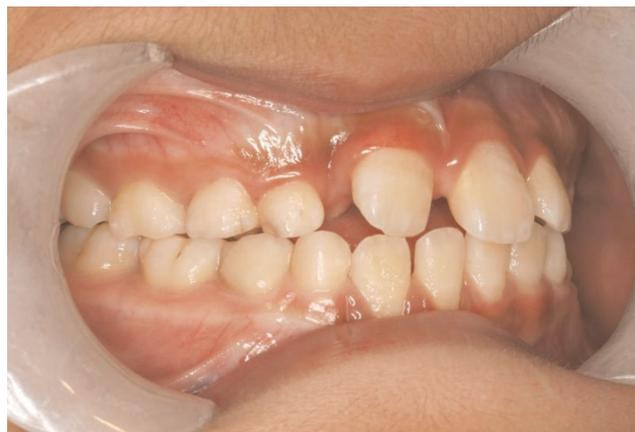

**Figure 3.** Tooth 11 in edge to edge position with tooth 42.



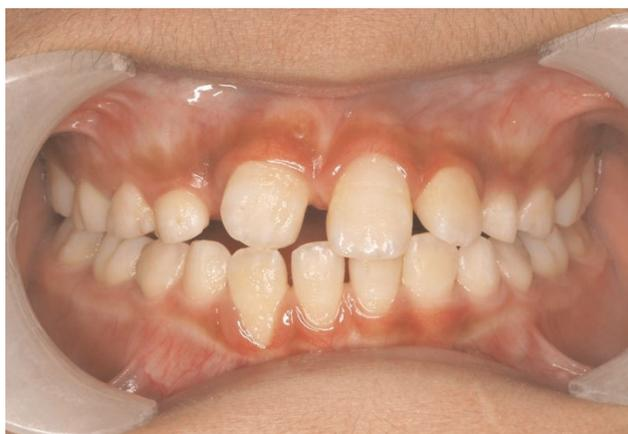

**Figure 4.** Buccal gingival recession of tooth 42 resulted from traumatic occlusion between teeth 11 and 42.

and 21 were fully developed with normal root lengths (Figure 6). The band on tooth 16 (Figure 6) was the space maintainer.

### Discussion

An anterior crossbite may cause mandibular displacement which leads to various dental problems. Early correction of the anterior crossbite may facilitate the eruption of canines and premolars into Class I [3], eliminates traumatic occlusion to the incisors [4,5] (which may lead to dehiscence and gingival recession), providing a normal environment for growth of the maxilla [6], and can often improve the self esteem of the child [7-9]. Therefore early correction of the crossbite is indicated. In this case, correction of the anterior crossbite was postponed in view of the open apex. The crossbite subsequently self-corrected. It should be noted that this is not common. It is



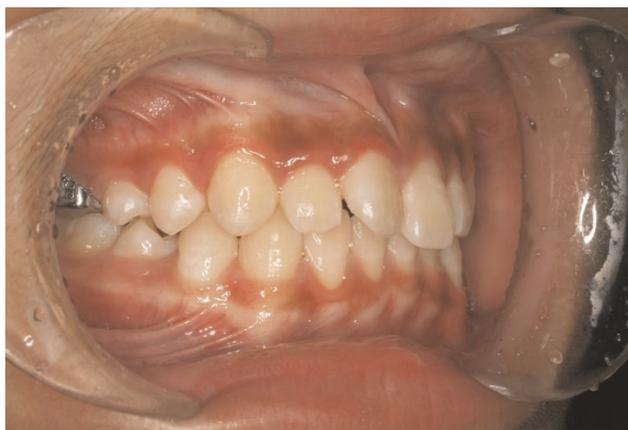

**Figure 5.** Anterior crossbite between teeth 11 and 42 corrected with normal overbite and overjet.



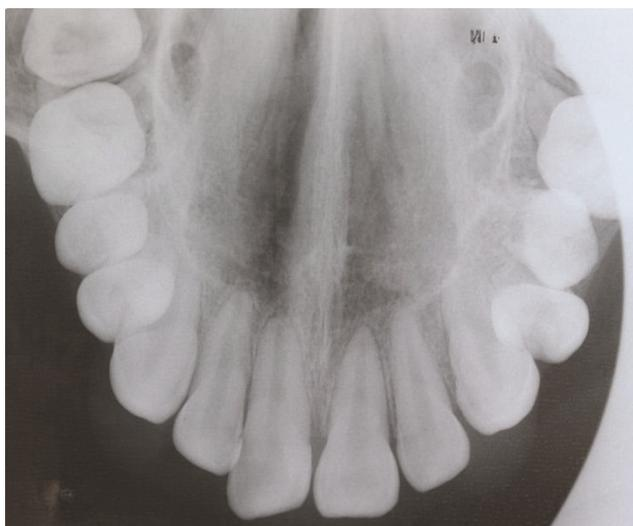

**Figure 6.** Root apex of tooth I1 matured with normal length.

usually necessary to correct the crossbite by orthodontic means as an interceptive measure and this case was an exception to this general condition. It is possible that the tongue may have proclined the incisor, as there was space to allow this to occur.

### Consent

Written informed consent was obtained from the patient for publication of this case report and accompanying images. A copy of the written consent is available for review by the Editor-in-Chief of this journal.

### Competing interests

The authors declare that they have no competing interests.

### Authors' contributions

CM conducted the clinical reviews and was a major contributor in writing the manuscript. RW supervised the case and helped in writing the manuscript. All authors read and approved the final manuscript.

### References

1. Lin JJ: **Differential diagnosis and management of anterior crossbite (II) - definitions.** In *Creative Orthodontics Blending the Damon System & TADs to manage difficult malocclusions*. 1st edition. Edited by Chang Ho-Hua. Taipei: Yong Chiem; 2007:17-26.
2. Hendrix I, Carels C, Kuijpers-Jagtman AM, Van 'T Hof M: **A radiographic study of posterior apical root resorption in orthodontic patients.** *Am J Orthod Dentofacial Orthop* 1994, **105**:345-349.
3. Rabie AB: **Diagnostic criteria for pseudo-Class III malocclusion.** *Am J Orthod Dentofacial Orthop* 2000, **117**:1-9.
4. Major PW, Glover K: **Treatment of anterior crossbite in early mixed dentition.** *J Can Dent Assoc* 1992, **58**:574-575; 578-579.
5. Rakosi T, Schilli W: **Class III anomalies: a coordinated approach to skeletal, dental and soft tissue problems.** *J Oral Surg* 1981, **39**:860-870.

6. Kapur A, Chawla HS, Utreja A, Goyal A: **Early class III occlusal tendency in children and its selective management.** *J Indian Soc Pedod Prev Dent* 2008, **26**:107-113.
7. Shaw WC, Meek SC, Jones DS: **Nicknames, teasing, harassment and salience of dental features among school children.** *Br J Orthod* 1980, **7**:75-80.
8. Shaw WC: **The influence of children's dentofacial appearance on their social attractiveness judged by peers and lay adults.** *Am J Orthod* 1981, **79**:399-415.
9. Campbell PM: **The dilemma of Class III treatment/early or late?** *Angle Orthod* 1983, **53**:175-191.

## Do you have a case to share?

Submit your case report today

- Rapid peer review
- Fast publication
- PubMed indexing
- Inclusion in Cases Database

**Any patient, any case, can teach us something**



**CASES  
NETWORK**

[www.casesnetwork.com](http://www.casesnetwork.com)